ISSN: 2637-4501



Annals of Gastroenterology and the Digestive System

**Open Access | Clinical Image** 

## **Tracheo-Esophageal Fistula Identified on UGI Endoscopy in a Child with Esophageal Stricture**

## \*Corresponding Author(s): Anuradha Rai

Chacha Nehru Bal Chikitsalaya, Raja Ram Kohli Marg, Geeta Colony, New Delhi, Delhi 110031, India Email: anuradharai2@gmail.com

Received: Sep 03, 2020 Accepted: Oct 26, 2020

Published Online: Nov 02, 2020

Journal: Annals of Gastroenterology and the Digestive System Publisher: MedDocs Publishers LLC

Online edition: http://meddocsonline.org/

Copyright: © Rai A (2020). This Article is distributed under the terms of Creative Commons Attribution 4.0 International License

## **Clinical image description**

Two month old male child presented at pediatric gastroenterology clinic of a tertiary care hospital in Delhi, India with persistent cough with choking during feeding. He also had vomiting after feed. On upper gastrointestinal endoscopy, esophageal stricture was seen at 13 cm from incisor with evidence of Tracheo-esophageal fistula adjacent to stricture. He was referred to Pediatric surgery for surgical closure of fistula.

**Teaching Point:** Persistent cough with feeding needs UGI Endoscopy and UGI Endoscopy can identify Tracheo-esophageal fistula.

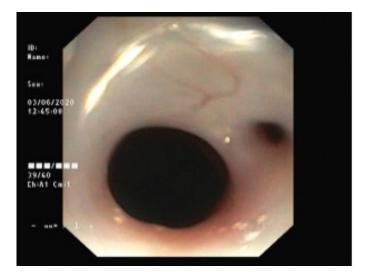



**Cite this article:** Rai A. Tracheo-Esophageal Fistula Identified on UGI Endoscopy in a child with Esophageal Stricture. Ann Gastroenterol Dig Syst. 2020; 3(1): 1025.

1