

Journal of Clinical Images

Open Access | Clinical Image

An Unusual Case of Fungal Thyroiditis in a Patient who was already on Antifungal Therapy

Shankar Upadhyayula1*; Mamatha Kambalapalli2

¹Associate professor of Infectious diseases, Akron Childrens Hospital, Akron, Ohio 44308, USA

²Associate professor of Endocrinology, Akron Childrens Hospital, Akron, Ohio 44308, USA

*Corresponding Author(s): Shankar Upadhyayula

Associate professor of Infectious diseases, Akron Childrens Hospital, Akron, Ohio, 44308

Tel: 3134002902, Fax: 3305433257; Email: supadhyayula@akronchildrens.org

Received: May 08, 2020 Accepted: Jul 01, 2020

Published Online: Jul 03, 2020 Journal: Journal of Clinical Images Publisher: MedDocs Publishers LLC

Online edition: http://meddocsonline.org/ Copyright: © Upadhyayula S (2020). *This Article is distributed under the terms of Creative Commons*

Attribution 4.0 International License

Clinical image description

A 9-year-old girl was started on induction chemotherapy for Pre-B Acute lymphoblastic leukemia. 2 weeks into treatment she developed fever and hematemesis. Computerized Tomographic scans (CT) of sinus, chest and abdomen demonstrated esophagitis, colitis and pancreatitis, else unremarkable. Esophageal biopsy showed numerous fungal yeast and hyphae. Due to limited tissue availability only surgical pathology was pursued, culture was not sent. Serial blood cultures were sterile. Fever and hematemesis improved on treatment with Micafungin. However, 10 days into treatment fevers relapsed. Repeat CT scans about two weeks in to Micafungin treatment detected multiple kidney lesions and enlarged, heterogenous thyroid gland (new findings). Thyroid Ultrasound confirmed solid appearing, multiple hypo echoic areas in both lobes (Figure 1). This was felt to be

suspicious for fungal thyroiditis vs neoplastic infiltration. Micafungin was discontinued and patient was placed on amphotericin deoxycholate. She became afebrile, but had difficulty tolerating amphotericin. Biopsy of thyroid nodule was performed, and fungal cultures were negative but, candida albicans DNA was detected. Patient was transitioned to fluconazole monotherapy. Repeat scans 3 months into treatment showed improvement of lesions both in kidney and thyroid. Micafungin is a highly protein bound drug and is known to penetrate poorly into nervous system, ocular fluids and urine. Not much is known about thyroid penetration. This case suggests that thyroid penetration is likely poor. Knowledge of echinocandin pharmacokinetics is important in treating disseminated candidal infections.



Cite this article: Upadhyayula S, Kambalapalli M. An Unusual Case of Fungal Thyroiditis in a Patient who was already on Antifungal Therapy. J Clin Images. 2020; 3(1): 1056.

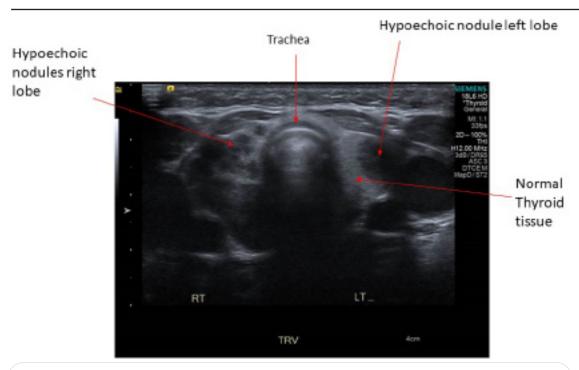

Figure 1: Ultrasound scan of the thyroid gland demonstrating multiple hypoechoic areas in both lobes.