

## **Journal of Clinical Images**

Open Access | Clinical Image

## "Dermatofibrosarcoma Metastasis Replacing Entire Left Lung"

Priyal Agarwal\*; Venumadhavi Gogineni; Rakesh Gami; Merryl Treasa Varghese

Department of internal Medicine, Michigan State University, Michigan.

## \*Corresponding Author(s): Priyal Agarwal

Department of internal Medicine, Michigan State University, 313 North Cedar Street Apt no 512, Michigan.

Tel: 2482310360, Fax: 5173645185;

Email: agarwa96@msu.edu & priyalag92@gmail.com

Received: Jun 21, 2021 Accepted: Jul 05, 2021

Published Online: Jul 07, 2021

Journal: Journal of Clinical Images

Publisher: MedDocs Publishers LLC

Online edition: http://meddocsonline.org/
Copyright: © Agarwal P (2021). This Article is
distributed under the terms of Creative Commons

Attribution 4.0 International License

## **Clinical image description**

A 42-year-old male was transferred to the intensive care unit from a peripheral ER, after he was intubated emergently for respiratory distress, at night. History was limited on arrival. Initial CXR showed complete opacification of left hemithorax with mediastinal shift (Figure 1). CT chest showed complete filling of left hemithorax by a heterogenous mass (Figure 2, notice density similar to liver tissue). Interpretation of these radiological findings was puzzling in the absence of history and medical records. Next morning, we were able to obtain patient's medical records. Patient was found to have dermatofibrosarcoma

which had metastasized to lungs few years ago. Metastatic lesion had replaced the entire left lung (as seen on PET scan, Figure 3). Interestingly, the lung metastasis was similar in size when compared to previous imaging without any evidence of progression. Family endorsed that the patient was fairly asymptomatic from respiratory standpoint at home prior to this hospitalization. Later, patient developed septic shock secondary to Fournier's gangrene and subsequently passed away despite aggressive medical efforts.



Cite this article: Agarwal P, Gogineni V, Gami R, Varghese MT. Dermatofibrosarcoma Metastasis Replacing Entire Left Lung. J Clin Images. 2021; 4(1):1095.

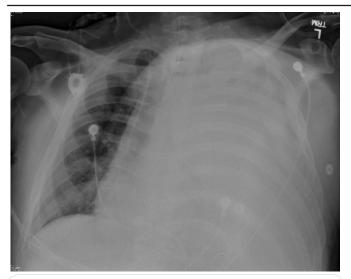

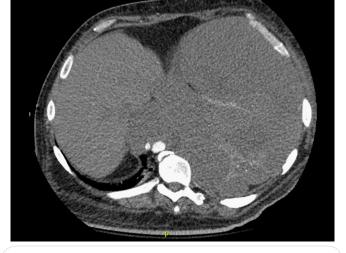

Figure 1 Figure 3

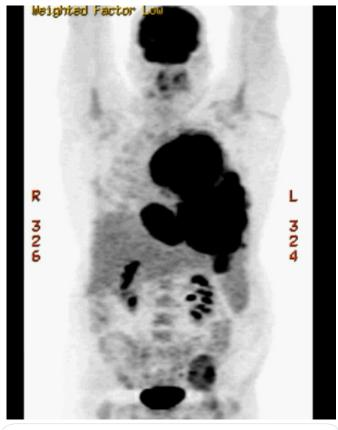

Figure 2