

Journal of Clinical Images

Open Access | Clinical Image

Dichorionic Diamniotic Twin Pregnancy with Single Fetal Demise

Anjum Kehkashan¹*; Ramsha Fatima²

¹Obstetrics and Gynaecology Department, Deccan College of Medical Sciences, Owaisi Hospital and Research Centre, Hyderabad, Telangana, India

²Deccan College of Medical Sciences, Hyderabad, Telangana, India.

*Corresponding Author(s): Anjum Kehkashan

Associate Professor, Obstetrics and Gynaecology Department, Deccan College of Medical Sciences, Owaisi Hospital and Research Centre, Hyderabad -500058, Telangana, India.

Tel: +91-970-11-00-279, Fax: 040-66846229; Email: dranjumkehkashan@gmail.com

Received: Jul 23, 2020 Accepted: Aug 26, 2020

Published Online: Aug 28, 2020 Journal: Journal of Clinical Images Publisher: MedDocs Publishers LLC

Online edition: http://meddocsonline.org/ Copyright: © Kehkashan A (2020). *This Article is distributed under the terms of Creative Commons*

Attribution 4.0 International License

Clinical image description

A 25 year old lady with 32 weeks of twin pregnancy came to the Gynecology and Obstetric department at Owaisi Hospital, Hyderabad for regular antenatal checkup in August 2019. She was asked to take up Ultrasound Growth scan. On ultrasound it showed discordant growth of the twins. Antenatal doppler was suggestive of twin B demise (no fetal pulsations were seen) whereas twin A was normal. She was admitted in the hospital and monitored regularly to prevent complications to her as well as to the surviving twin. Investigations like antenatal doppler, coagulation test and complete blood picture were normal.

At 37 weeks of gestational age she underwent lower segment caesarean section. Twin A was alive normal healthy male

baby with 2.8 kg of weight and Apgar score of 8 whereas twin B was dead and mace ated.

She was followed up along with her live baby weekly twice for about a month. Investigations like complete blood picture and coagulation test were repeated with normal outcomes. Breast feeding and baby's growth was also normal thus both mother and child were healthy.

This was a rare case of Dichorionic Diamniotc twin pregnancy with single fetal demise which was confirmed at 32 weeks of gestational age thus it was carefully managed by monitoring mother and the surviving child.



Cite this article: Kehkashan A, Fatima R, Dichorionic Diamniotic Twin Pregnancy with Single Fetal Demise. J Clin Images. 2020; 3(1): 1062.

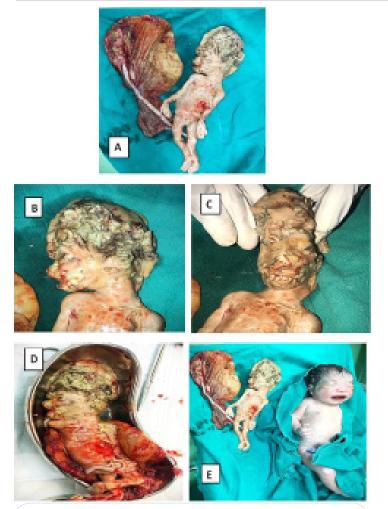

Figure 1: Showing dead and macerated fetus of 32 weeks of gestational age along with its plancenta. (B) and (c) showing the head of the dead fetus. (D) Twin B immediately after birth. (E) Both twin A and twin B.