

Journal of Clinical Images

Open Access | Clinical Image

Familial Cervical Rib

Taku Suzuki¹; Hiroo Kimura¹; Noboru Matsumura¹; Kazuki Sato²; Takuji Iwamoto¹*

¹Department of Orthopaedic Surgery, Keio University School of Medicine, 35 Shinano-machi, Shinjuku, Tokyo 160-8582, Japan. ²Institute for Integrated Sports Medicine, Keio University School of Medicine 35 Shinano-machi, Shinjuku-ku, Tokyo 160-8582, Japan.

*Corresponding Author(s): Takuji Iwamoto

Department of Orthopaedic Surgery, Keio University School of Medicine, 35 Shinano-machi, Shinjuku, Tokyo 160-8582, Japan.

Tel: +81-3-5363-3812; Fax: +81-3-3353-6597;

Email: iwatakuji@gmail.com

Received: Aug 07, 2020 Accepted: Oct 28, 2020

Published Online: Nov 04, 2020 Journal: Journal of Clinical Images Publisher: MedDocs Publishers LLC

Online edition: http://meddocsonline.org/

Copyright: © Iwamoto T (2020). This Article is distributed under the terms of Creative Commons Attribution

4.0 International License

Clinical image description

A 53-year-old female and her 20-year-old daughter presented with neck pain after a traffic accident. They were diagnosed with a cervical sprain injury. Radiography of the neck incidentally revealed bilateral cervical ribs on the seventh cervical vertebra in both patients (Figure 1A: Mother, 1B: Daughter). Since they had no neurologic symptoms prior to the accident, no treatment was performed for the cervical ribs. A cervical rib is a supernumerary rib which arises from the seventh cervical ver-

tebra. It occurs in approximately 0.2-0.5% of the population. The brachial plexus or vascular bundle is sometimes entrapped by the cervical rib, resulting in motor and sensory disturbances (ie, thoracic outlet syndrome). HOX gene expression is known to be involved in the development of cervical ribs, although it is difficult to confirm a familial association in clinical practice because of the rare frequency. The occurrence of the cervical ribs in these patients suggests a familial tendency.



Cite this article: Suzuki T, Kimura H, Matsumura N, Sato K, Iwamoto T. Familial Cervical Rib. J Clin Images. 2020; 3(1): 1074.

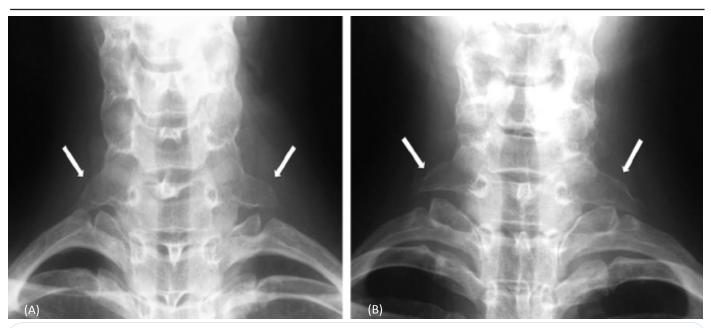

Figure 1: Familial bilateral cervical ribs arising from the seventh cervical vertebra (A: Mother, B: Daughter).