

Journal of Clinical Images

Open Access | Clinical Image

Posterior cortical atrophy

Panitha Jindahra¹*; Witaya Sungkarat²

¹Division of Neurology, Department of Medicine, Faculty of Medicine Ramathibodi Hospital, Mahidol University, Bangkok, Thailand

²Department of Radiology, Faculty of Medicine, Ramathibodi Hospital, Mahidol University, Bangkok, Thailand

*Corresponding Author(s): Panitha Jindahra

Division of Neurology, Department of Medicine, Faculty of Medicine Ramathibodi Hospital, Mahidol University, Bangkok, Thailand Tel: 0066-220-11-386; Email: panitha.jin@mahidol.ac.th

Received: Mar 04, 2020 Accepted: Apr 02, 2020 Published Online: Apr 07, 2020 Journal: Journal of Clinical Images Publisher: MedDocs Publishers LLC Online edition: http://meddocsonline.org/ Copyright: © Jindahra P (2020). This Article is distributed under the terms of Creative Commons Attribution 4.0 International License

Clinical image description

A 70-year-old right-handed female presented with slowly progressive blurred vision in the last four years. She had difficulty walking downstairs as each step appeared at the same level. The level of the steps became more apparent when applying color label tapes on the steps. She had difficulty walking in a crowd, finding an object on a table, and reading a book. She could not identify the level of water unless there were water ripples.Examinations showed corrected visual acuity of 20/30 on the right and 20/40 on the left. She could not read any Ishihara plates in both eyes but performed the Farnsworth D-15 color test relatively well. Computerized visual field tests revealed right incongruous homonymous hemianopia and left incomplete homonymous inferior quadrantanopia. By using Rama Motion Perimetry (https://rama.mahidol.ac.th/vrt/), mo-

tion perception of small targets was well preserved even in the blind areas with 90.4% correct scores while the scores of medium and large targets were 37.5% and 0%, respectively. The stimulus, a black dot moving in a circle, appeared randomly on a screen. The results suggested that the motion pathway has a different route from the retino-geniculo-cortical pathway. Visuospatial and visuoperceptual tasks were partially impaired. She could not read what she had written. Other ophthalmological, cognitive functions, and neurological examinations were unremarkable.Three-Dimensional Turbo Field Echo (3DTFE) Magnetic Resonance Imaging (MRI) demonstrated bilateral occipito-parietal and occipito-temporal atrophy. The atrophy was predominant on the left side (Figure 1). The clinical presentations fulfilled the criteria of posterior cortical atrophy [1]. She was prescribed an acetylcholinesterase inhibitor.



Cite this article: Jindahra P, Sungkarat W. Posterior cortical atrophy. J Clin Images. 2020; 3(1): 1030.

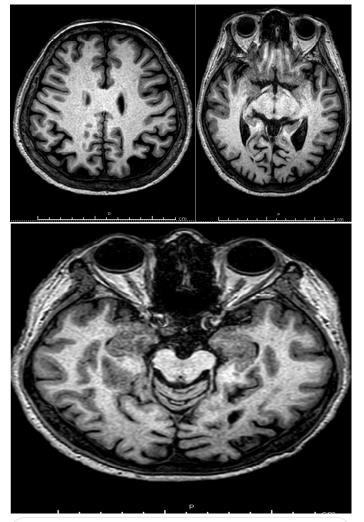

Figure 1: Axial 3DTFE MRI scans demonstrated bilateral occipito-parietal and occipito-temporal atrophy. The atrophy was predominant in the left parietal lobe.

Reference

1. Crutch SJ, Schott JM, Rabinovici GD, Murray M, Snowden JS, et al. Consensus classification of posterior cortical atrophy. Alzheimers Dement. 2017; 13: 870-884.