

Journal of Clinical Images

Open Access | Clinical Image

Rare Case of Liposarcoma of Hypopharynx Masquerading as Esophageal Lipoma

Priyal Agarwal*; Venumadhavi Gogineni; Rakesh Gami Department of Internal Medicine, Michigan State University, USA.

*Corresponding Author(s): Priyal Agarwal Department of internal Medicine, Michigan State University, 313 North Cedar Street Apt no 512, Michigan. Tel: 2482310360, Fax: 5173645185; Email: agarwa96@msu.edu & priyalag92@gmail.com

Received: Jun 24, 2021 Accepted: Jul 13, 2021 Published Online: Jul 15, 2021 Journal: Journal of Clinical Images Publisher: MedDocs Publishers LLC Online edition: http://meddocsonline.org/ Copyright: © Agarwal P (2021). This Article is distributed under the terms of Creative Commons

Clinical image description

Attribution 4.0 International License

A 33-year-old female with no past medical history presented with a 3-month history of cough, slowly progressive dysphagia, and recent onset noisy breathing. The patient denied any loss of weight, hematemesis, or family history of malignancy. Physical exam was notable for mild inspiratory stridor and was otherwise unremarkable. CT neck showed a smooth hypodense fatty mass extending from the hypopharynx into the cervical esophagus. The radiological appearance of the mass was consistent with a lipoma (Figure 1). Barium swallow study showed similar hypopharyngeal and proximal esophageal mass corresponding to the lipomatous mass seen on CT (Figure 2).

The patient was admitted with an initial diagnosis of lipoma of the esophagus. However, on upper GI endoscopy, the mass was seen to be originating from the hypopharynx instead. The mass was found to be externally compressing the esophagus (Figure 3). The patient underwent an excisional biopsy, which turned out to be a liposarcoma.



Cite this article: Agarwal P, Gogineni V, Gami R. Rare Case of Liposarcoma of Hypopharynx Masquerading as Esophageal Lipoma. J Clin Images. 2021; 4(1):1096.

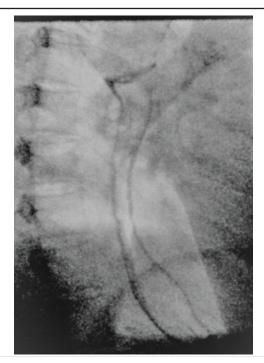

Figure 1

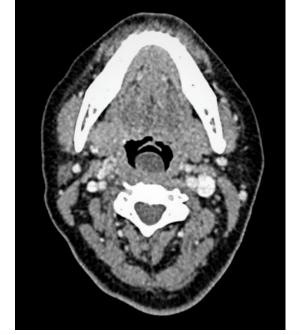

Figure 2

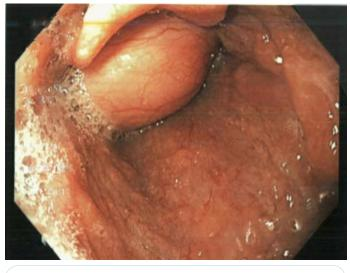

Figure 3